A Sertoli-Leydig tumor in an 18-year-old patient

Denise Ladowsky ¹, Eugenia Lamas Majek ¹, IgnacioMaccio ¹, Mariano Volpacchio ², Silvina Di Lella ¹, Vanesa Straminsky 1, Samanta Peri Cruzado 1, Viviana Mesch 3, Florencia Falcon 4, Silvio Tatti 5, Gladys Fernández 1

1 Gynecologic Endocrinology Unit, Gynecology Division. Buenos Aires University Hospital. Argentina; 2 Imaging Diagnosis Division. Hospital de Clínicas José de San Martín. UBA. Argentina; 3 Clinical Biochemistry Department. Hospital de Clínicas José de San Martín. UBA. Argentina; 4 Gynecologic Pathology Division, Pathology Department. Buenos Aires University Hospital. Argentina; ⁵ Gynecology Division. Buenos Aires University Hospital. Argentina

ABSTRACT

Sertoli-Leydig cell tumor is a rare sex cord-stromal tumor of the ovary that accounts for less than 0.5% of all primary ovarian neoplasms. Since these tumors have testicular cell types (Sertoli and Leydig cells), androgenic symptoms are common, causing signs of virilization (e.g., hirsutism, acne, irregular menstrual periods, male-pattern baldness, loss of female fat distribution, and hoarse voice). In many cases, secondary amenorrhea is the only symptom of the disease. This leads to an intensive search for the source of the disorder.

We report the case of an 18-year-old woman who presented with amenorrhea of two years' duration and severe virilization with hirsutism, clitoromegaly and hoarse voice. Her testosterone levels were in male ranges. Imaging examination showed a mass in her left ovary. The tumor was removed with surgery and the pathological examination revealed a "moderately differentiated Sertoli-Leydig tumor". The patient's serum testosterone levels normalized a few days after treatment and her menses resumed spontaneously one month after the operation.

KEYWORDS

Hyperandrogenism, ovarian tumours, Sertoli-Leydig tumor, virilization.

Introduction

Sertoli-Leydig cell tumors (SLCTs) are rare, accounting for less than 0.5% of ovarian neoplasms; moderately and poorly differentiated forms are the most common. They can occur at any age, but are usually found more frequently in women aged between 20 and 30 years [1]. Between 40% and 60% of patients are virilized, while occasional patients have estrogenic manifestations. Clinically, there is defeminization characterized by amenorrhea, atrophy of the breasts, and loss of subcutaneous fatty deposits, which is often the first expression of the disease. This is followed by signs of masculinization, such as clitoral hypertrophy, and voice deepening. Usually, the female characteristics return after excision of the tumor, but the manifestations of masculinization disappear slowly [2].

A solid or mixed (solid and cystic) mass may be identified on ultrasound (US), computed tomography (CT) or magnetic resonance imaging (MRI). Over 97% of SLCTs are unilateral [3]. They range in size from 2 to 35 cm (mean 12–14 cm).

The overall prognosis of SLCTs is favorable, but the prognosis correlates with tumor grade and histological subtype. Patients with well differentiated tumors have close to 100% survival. Moderately differentiated tumors display malignant behavior in 10% of cases, while poorly differentiated ones do so in 13–59% [4]. The malignancy rate is low; malignancy manifests as pelvic and abdominal dissemination, and not as distant metastases [5]. Heterologous elements, a retiform pattern, tumor rupture and spread outside the ovary (stage II or higher tumor stage) are adverse prognostic factors.

Article history

Received 29 Apr 2020 - Accepted 18 Aug 2020

Contact

Denise Ladowsky; ginecoendocrino.htaldeclinicas@gmail.com Gynecologic Endocrinology Unit. Gynecology Division. Córdoba 2351 (C1120) Buenos Aires. Argentina

Case

An 18-year-old female presented to the Section of Gynecological Endocrinology of our hospital in December 2018, referred by a private doctor for evaluation of presenting signs of virilization with secondary amenorrhea for two years.

Personal history:

Menarche at the age of 13, regular menstrual cycles until 2016. No sexual debut. Last menstrual period reported in September 2016, with deepening of the voice since then.

Physical examination:

Height: 1.60 m. Weight: 50.700 kg. BMI: 19.8. Waist circumference: 73 cm. Normal blood pressure. Acne on face, chest, abdomen and buttocks; hair on face, back, chest and abdomen. Breast atrophy (the patient reported a decrease of two bra sizes). Clitoromegaly of approximately 4 cm. The patient reported an increase in her body hair since she was 10 years old (Figure 1).

Investigations performed:

- Gynecological US: Uterus in anteversion and anteflexion and measuring 54x39x52 mm, endometrial thickness 5.6 mm, right ovary measuring 24x27x26 mm with a volume of 9.5



Figure 1 Left: Clitoromegaly. Right: Breast atrophy.

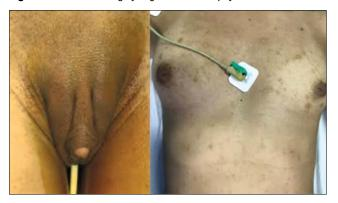

cm³, left ovary measuring 56x34x51 mm with a volume of 51 cm³. No microfollicles visible.

- Laboratory:
- a) Luteinizing hormone (LH) 2.9IU/l
- b) Follicle-stimulating hormone (FSH) <1IU/l
- c) Estradiol 34 pg/ml
- d) Testosterone 7.65 ng/ml
- e) Dehydroepiandrosterone sulfate (DHEA-S) 3290 ng/ml
- f) Cortisol 16.6 ng/ml
- g) D4-Androstenedione (D4A) 4.6 ng/ml

Blood tests for ovarian tumor markers including beta-human chorionic gonadotropin, Ca 125, Ca 19-9, carcinoembryonic antigen and alpha-fetoprotein were normal.

- MRI with gadolinium contrast was not performed due to patient's intolerance.
- CT scan of the abdomen and pelvis with IV contrast: liver, spleen, pancreas, kidneys and both adrenal glands were unremarkable. Left ovarian enlargement due to multilobar formation of soft tissue density containing some areas of liquid density, with a global measurement of 4.5x3.2 cm, compatible with a solid lesion. Absence of free liquid. No images compatible with peritoneal implants were observed (Figure 2).

In view of the raised serum testosterone level and pelvic CT findings, the initial impression was an androgen-producing tumor

Figure 2 Left ovarian enlargement due to a multilobar formation.

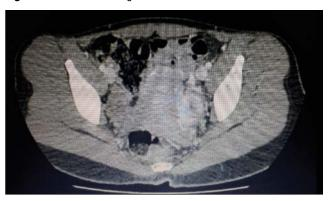

of ovarian origin. Laparoscopic surgical removal of the tumor lesion was proposed, which was performed on March 22, 2019. Intraoperative findings included a regularly enlarged left ovary; the other intrapelvic organs were preserved. Laparoscopic lumpectomy was performed with preservation of the remaining ovarian tissue. A sample of peritoneal fluid was taken. The patient's progress was good and she was discharged on the 3rd postoperative day. Histology confirmed the diagnosis of a moderately differentiated SLCT with heterologous elements. The abdominal fluid cytology was negative (Figure 3). The first follow-up lab tests a week after surgery gave the following results (Table 1):

- LH 11.3IU/I
- FSH 7IU/I
- Total testosterone 0.37 ng/ml
- DHEA-S 2160 ng/ml
- Estradiol and D4A: no reagents available.

The patient reported spontaneous menstruation 27 days after surgery, an improvement in voice and hair alterations with a decrease in depilatory frequency (from twice a day to once a week). She continued with outpatient monitoring. Her testosterone levels normalized. Clinically, there appears to have been a decrease in her body hair. At the 3- and 6-month follow ups, the patient's progress was good, with no evidence of metastasis or recurrent disease (Figure 4).

Figure 3 Moderately differentiated Sertoli Leydig cell tumor. Left: Retiform pattern. Right: Heterologous component.

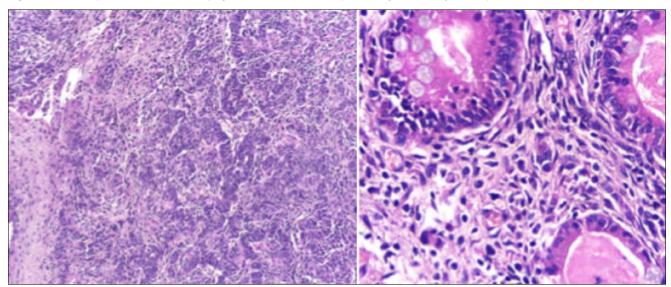

Table 2 Comparison between pre- and postoperative hormonal values.

HORMONE SERUM CONCENTRATION	PREOPERATIVE RESULTS	POSTOPERATIVE RESULTS	NORMAL RANGE
FSH (UI/I)	<1	7	5-25
LH (UI/I)	2.9	11.3	5-30
Estradiol (pg/ml)	34	n.a.	
DHEA-S (ng/ml)	3290	2160	<4300
D4A (ng/ml)	4.6	n.a.	0.3-3.5
Total testosterone (ng/ml)	7.65	0.37	<0.48
Cortisol (ng/ml)	16.6		6.2-18
FSH: follicle-stimulating hormone; LH: luteinizing hormone; DHEA-S: dehydroepiandrosterone sulfate; D4-androstenedione; n.a.: not available			

Figure 4 Physical examination at 3-month follow up.

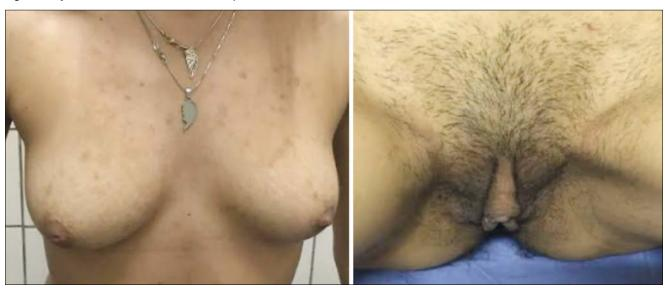

Discussion

SLCT is a rare sex cord-stromal tumor that accounts for approximately 0.5% of all ovarian neoplasms. Its histology varies depending on the grade, and it is composed of sex cord cells (Sertoli cells) and stromal cells (Leydig cells).

Almost all cases are unilateral (97%) and generally confined to the ovary at diagnosis [3].

This tumor can appear at any age, being more frequent in women aged 20-30 years ^[2]. Our patient was 18 years old. The SLCT or androblastoma is characterized by the production of androgens, so the clinical manifestations are, in 40-60% of cases, symptoms and signs of virilization, such as a hoarse voice, abnormal hair distribution, hirsutism, clitoromegaly, menstrual abnormalities, chronic anovulation and infertility, all associated with abnormal laboratory tests, such as elevated plasma testosterone (at least 2.5 times its normal value) ^[5,6]. In the reported case, strong signs of virilization (increased body hair with male distribution, clitoromegaly) were found. Our patient presented with rapid signs of virilization and secondary amenorrhea of 2 years' duration. Her initial laboratory tests showed total testosterone levels in tumor ranges. For this reason, we immediately

ordered imaging studies to test for adrenal or ovarian tumor production and ruled out other causes of hyperandrogenism, such as polycystic ovary syndrome, Cushing's disease, congenital adrenal hyperplasia, and so on.

SLCT has a non-specific appearance. On US, this tumor usually presents either as a distinct hypoechoic mass or a heterogeneous mass that is primarily solid with multiple cystic spaces. Small virilizing SLCTs may be easily detected using color Doppler US rather than transvaginal US alone. On CT images, a soft-tissue attenuating adnexal mass is usually seen. The solid tumor portions characteristically exhibit avid contrast uptake. Our patient's US failed to detect the presence of an ovarian mass, which was only identified by CT of the pelvis.

The prognosis of SLCT is good. The most important prognostic factors are the stage and degree of histologic differentiation ^[2,7]. Fortunately, in most cases, the disease is confined to the ovary (stage I) and, therefore, conservative management is possible ^[8-11].

In our patient, surgery was rapidly performed by the gynecology team, confirming the presence of a tumor confined to the left ovary (stage I); therefore, the tumor was removed. After surgery, testosterone levels returned to normal with a concurrent improvement in clinical hyperandrogenism.

This is a classic example of defeminization in a young woman caused by an androgen-producing tumor. Although the patient's condition is constantly improving (appropriate menstrual cycles, a decrease in depilatory frequency, restoration of breast size, and partial regression of clitoromegaly), as the pathologic examination revealed a moderately differentiated tumor, it is imperative to monitor her for recurrence. Therefore, a follow-up of her clinical condition (by assessing menstrual cycle regularity) and of her hormonal laboratory tests (by monitoring testosterone levels) will be crucial.

Conclusion

The SLCT is a very rare entity among ovarian tumors that should be suspected in young patients with a history of menstrual irregularity and signs of virilization. Fortunately, most cases present with disease confined to the ovary at the time of diagnosis, making conservative management possible with a view to preserving future fertility.

It would be interesting to assess whether the hyperandrogenic environment in this patient over the last two years will be followed by normal ovarian behavior or instead result in the development of clinical symptoms suggestive of polycystic ovary syndrome. For such an assessment, a long-term clinical and biochemical follow-up is required.

References

- Brandone N, Borrione C, Rome A, Maues de Paula A. [Ovarian Sertoli-Leydig tumor: a tricky tumor]. Ann Pathol. 2018;38:131-6.
- Flores OR. Tumor de células de Sertoli-Leydig (arrenoblastoma) maligno. Rev Méd Hondureisia. 1991; 59:29-33.
- Young RH. Sex Cord-Stromal, Steroid Cell, and Other Ovarian Tumors with Endocrine, Paraendocrine, and Paraneoplastic Manifestations. In: Kurman RJ, Ellenson LH. Ronnett BM, eds. Blaustein's Pathology of the Female Genital Tract. Springer, Boston, MA;2011:785-846.
- Sigismondi C, Gadducci A, Lorusso D, et al. Ovarian Sertoli-Leydig cell tumors. A retrospective MITO study. Gynecol Oncol. 2012; 125:673-6.
- Gautam P, Rao M, Gothwal M, Garg PK, Bhattacharya S. Sertoli-Leydig cell tumor of ovary: a rare case report with heterologous elements and focal marked anaplasia. Int J Appl Basic Med Res. 2019;9:62-4.
- Gallup DG, Talledo E. Management of the adnexal mass in the 1990s. South Med J. 1997;90:972-81.
- Castro BGR, Souza CP, Andrade CEMDC, Vieira MA, Andrade DAP, Reis RD. Ovarian Sertoli-Leydig cell tumors: epidemiological, clinical and prognostic factors. Rev Bras Ginecol Obstet. 2019;41:440-8.
- Zhang HY, Zhu JE, Huang W, Zhu J. Clinicopathologic features of ovarian Sertoli-Leydig cell tumors. Int J Clin Exp Pathol. 2014;7:6956-64. eCollection 2014.
- Tan EC, Khong CC, Bhutia K. A rare case of steroid cell tumor, not otherwise specified (NOS), of the ovary in a young woman. Case Rep Obstet Gynecol. 2019;2019:4375839.
- Fleckenstein G, Sattler B, Hinney B, Wuttke W, Osmers R, Emons G. Androblastoma of the ovary: clinical, diagnostic and histopathologic features. Onkologie. 2001;24:286-91.
- Macut D, Ilić D, Mitrović Jovanović A, Bjekić-Macut J. Androgen-secreting ovarian tumors. Front Horm Res. 2019;53:100-7.

Acknowledgements: We would like to thank Dr. Patricia Lembo for referring the patient

Conflict of interest statement: The authors state that they have no conflict of interest